EMAY ECG Report

User: vincent, Male, 75yrs
Recorded Time: Oct 29, 2025 8:33:16 AM
Duration: 30s

Heart Rate: 63 bpm
Leads: 1
Result: Possible - Arrhythmia



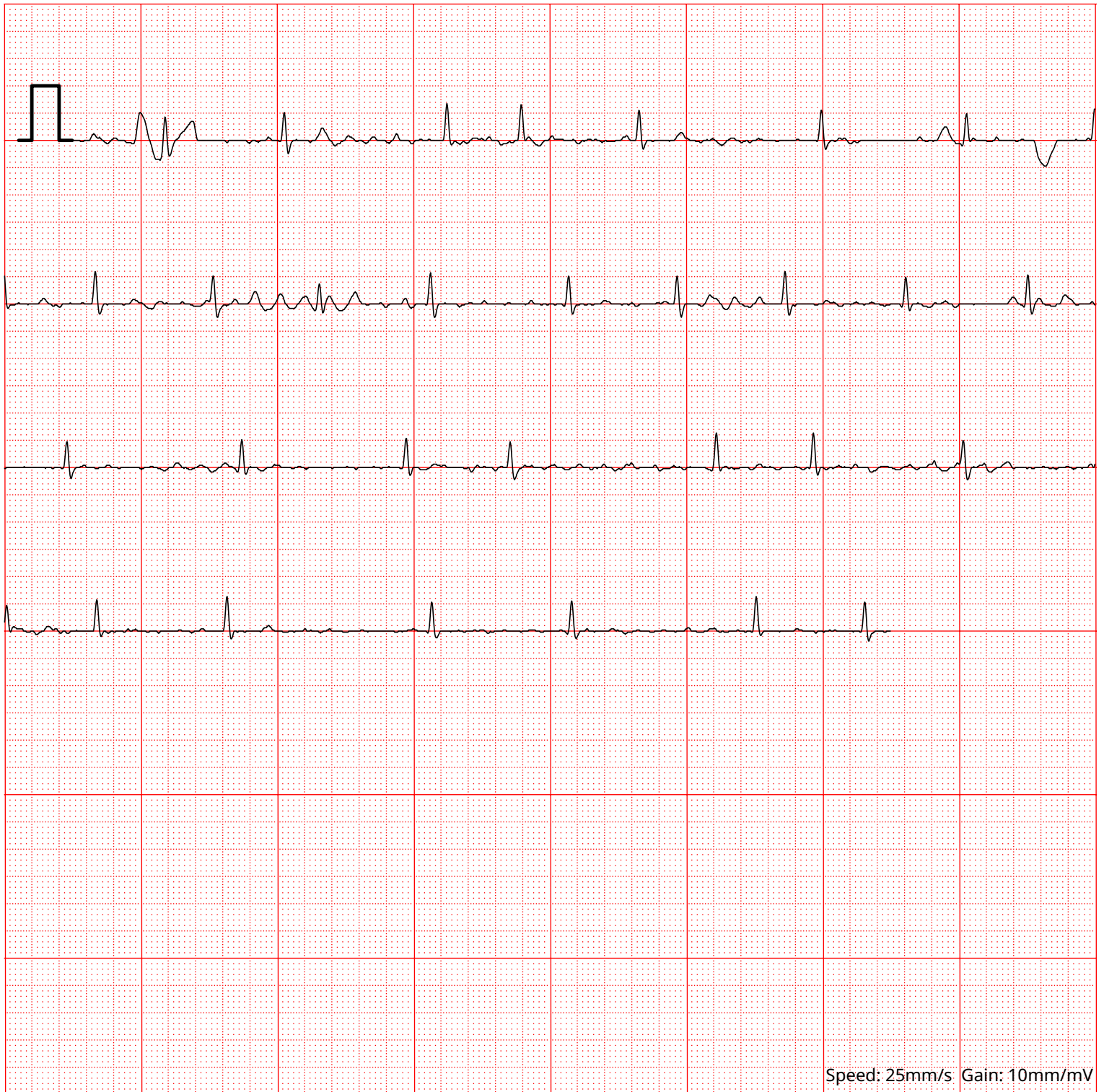

Speed: 25mm/s Gain: 10mm/mV

Remark: