# EMAY ECG Report

**User:** vincent, Male, 75yrs  
**Recorded Time:** Oct 29, 2025 4:30:36 AM  
**Duration:** 30s

**Heart Rate:** 66 bpm  
**Leads:** 1  
**Result:** Possible - Arrhythmia



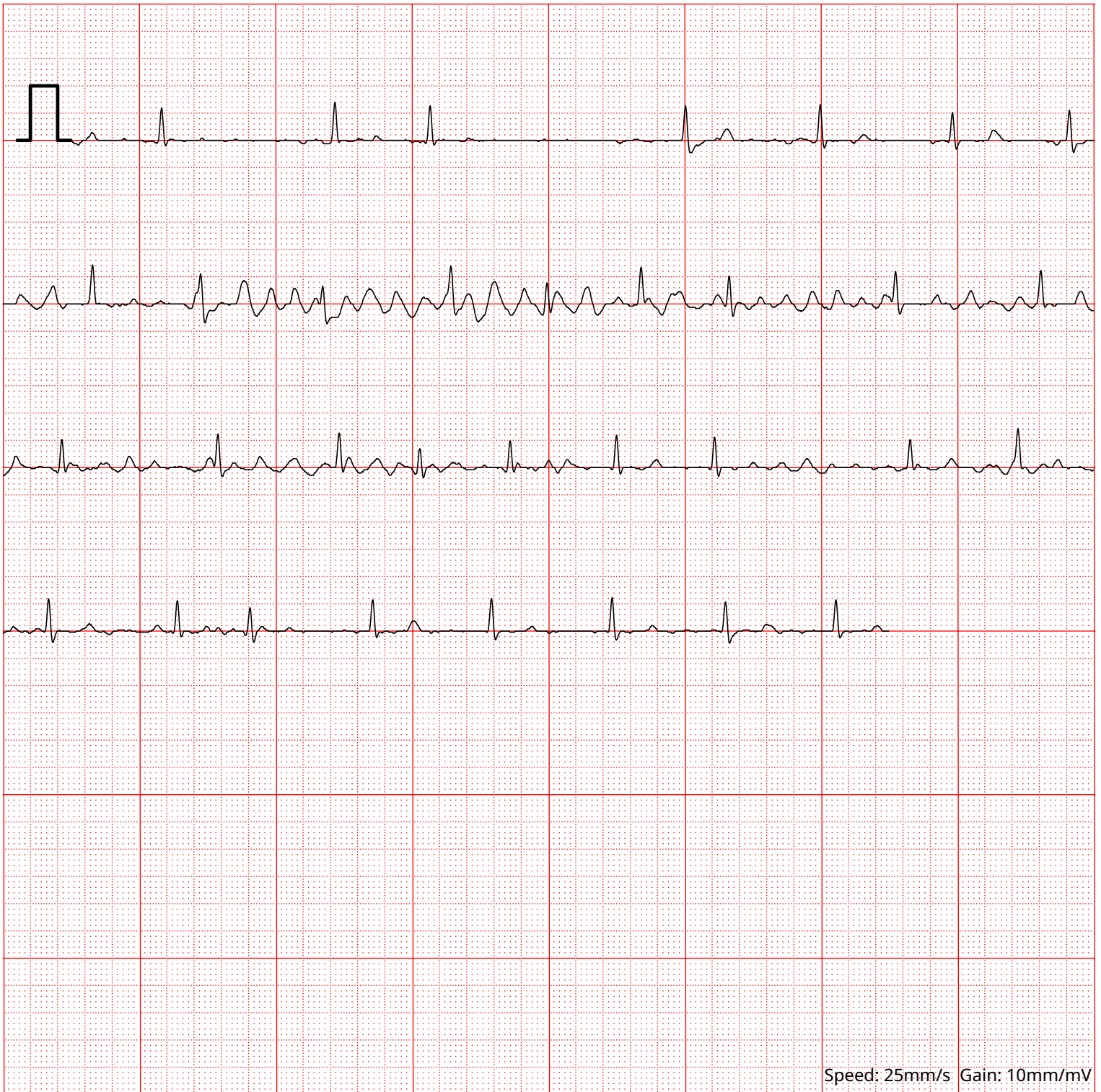

**Remark:**