

EMAY ECG Report

User: vincent, Male, 75yrs
Recorded Time: Nov 3, 2025 4:03:49 PM
Duration: 30s

Heart Rate: 104 bpm
Leads: 1
Result: Possible - Arrhythmia, Tachycardia

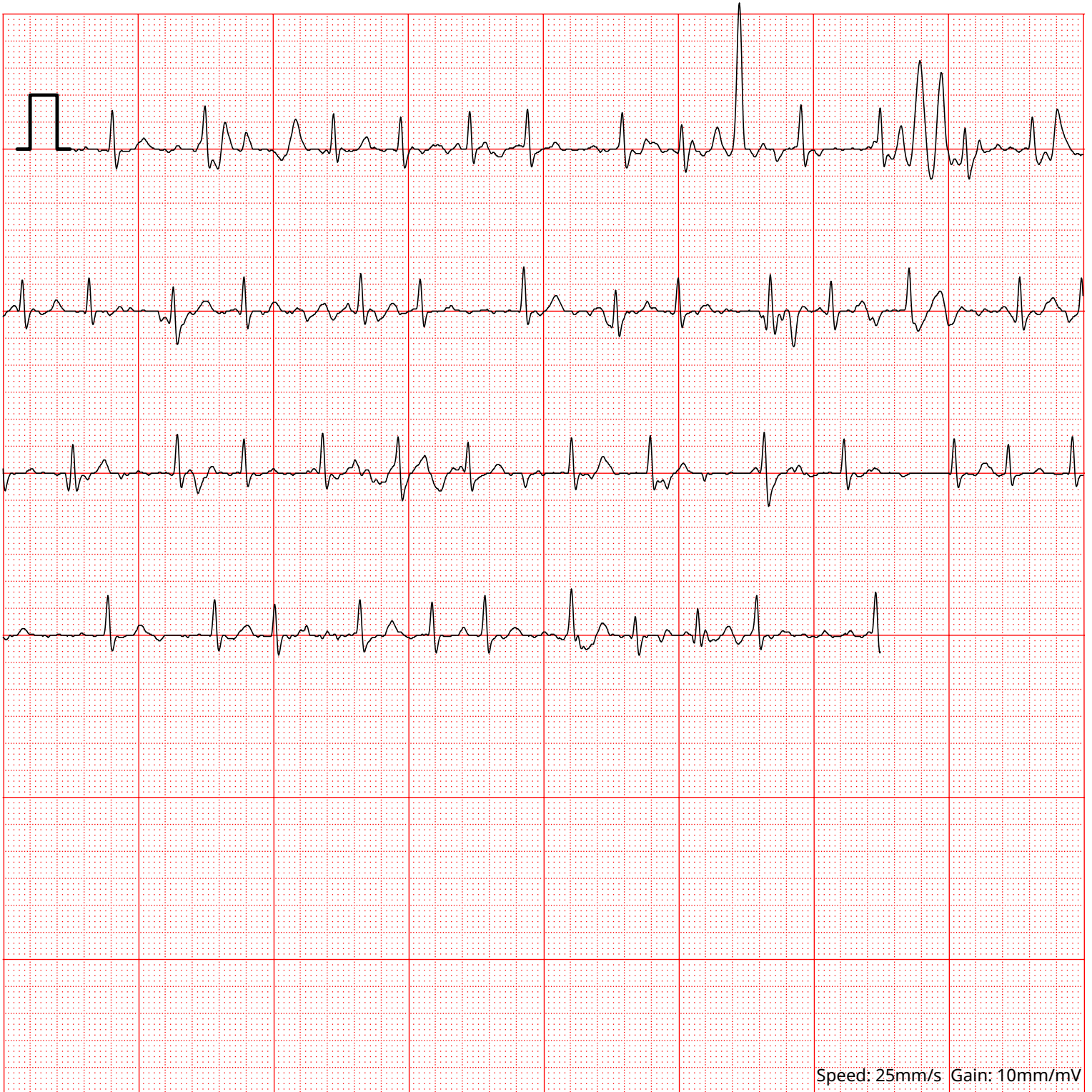

Remark: