# EMAY ECG Report

**User:** vincent, Male, 75yrs  
**Recorded Time:** Nov 12, 2025 10:42:41 AM  
**Duration:** 30s

**Heart Rate:** 129 bpm  
**Leads:** 1  
**Result:** Possible - Arrhythmia, Tachycardia



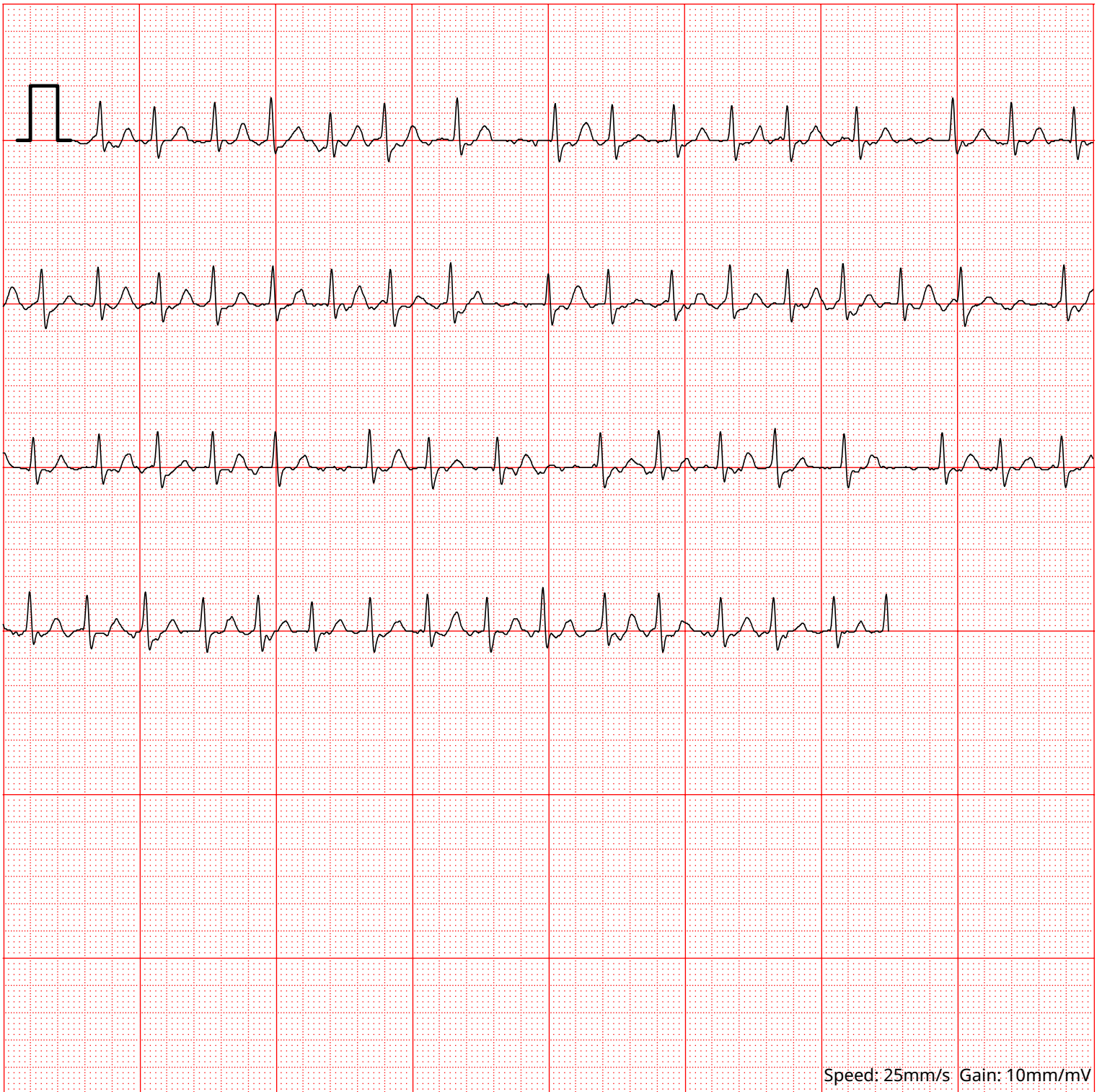

Speed: 25mm/s Gain: 10mm/mV

**Remark:**