

EMAY ECG Report

User: vincent, Male, 75yrs
Recorded Time: Dec 20, 2025 7:22:19 PM
Duration: 30s

Heart Rate: 132 bpm
Leads: 1
Result: Possible - ST Depression, Tachycardia

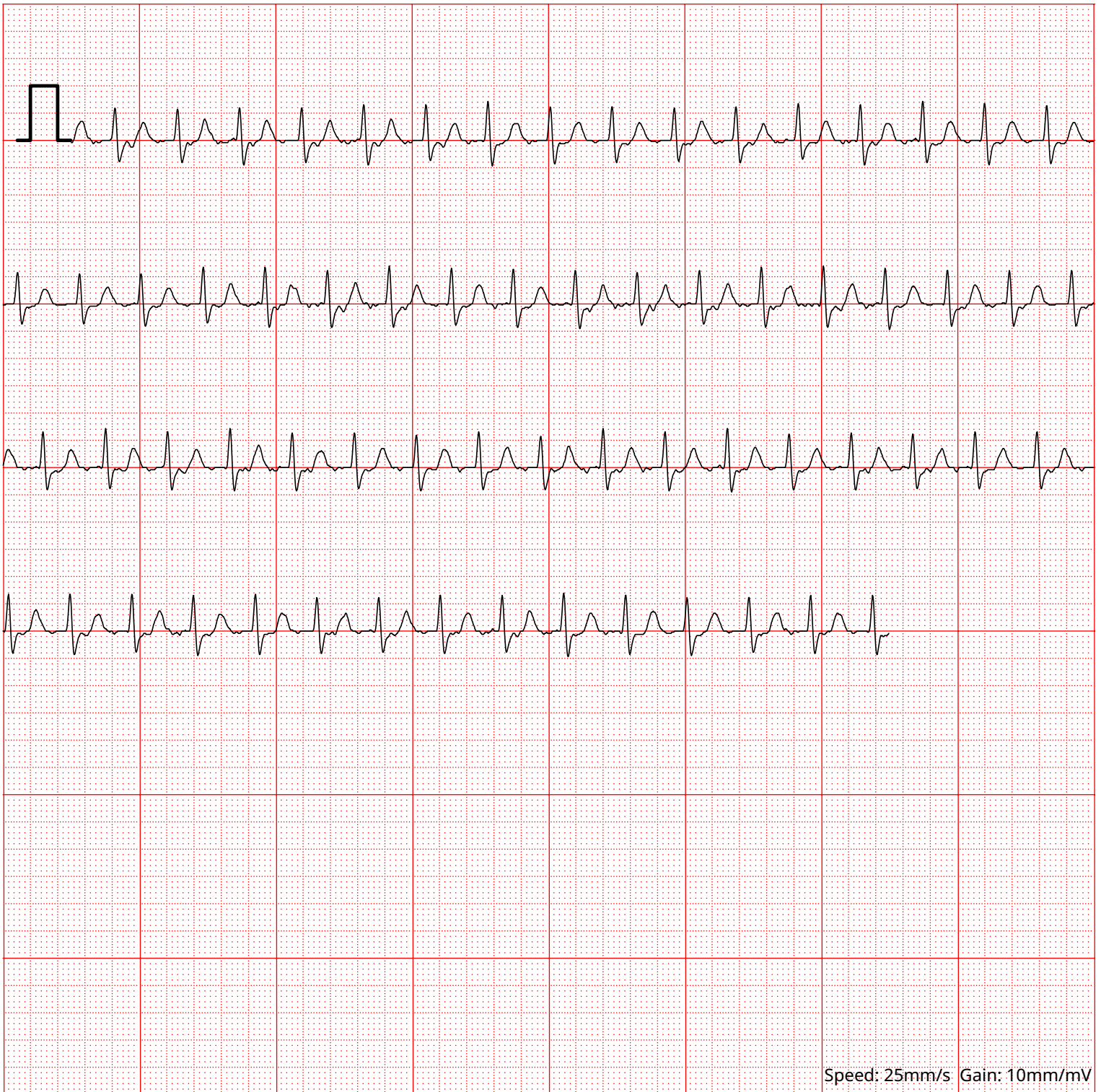

Remark: