

EMAY ECG Report

User: vincent, Male, 75yrs
Recorded Time: Dec 20, 2025 7:18:50 PM
Duration: 30s

Heart Rate: 125 bpm
Leads: 1
Result: Possible - ST Depression, Tachycardia, VPB RonT

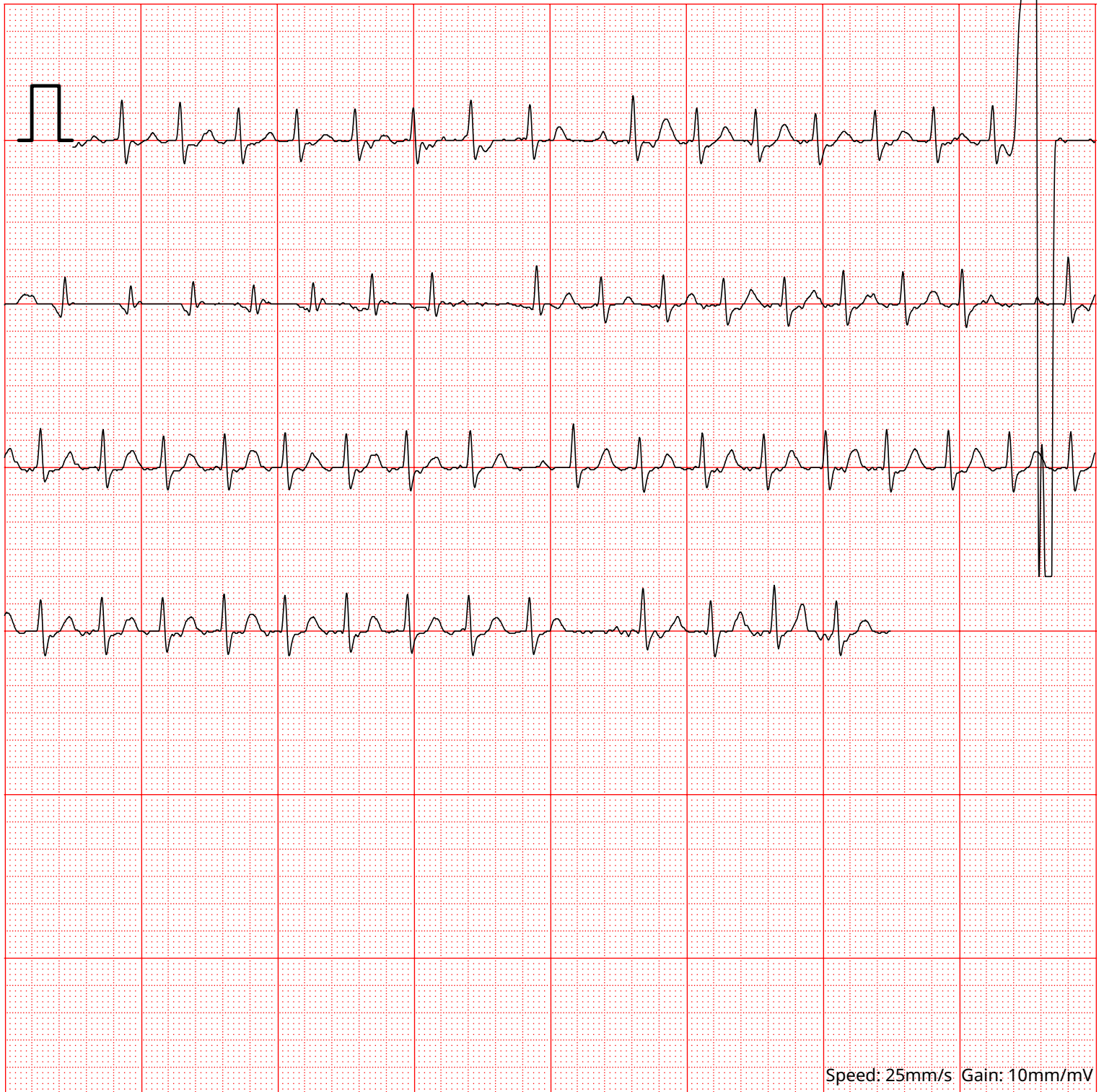

Remark: