

EMAY ECG Report

User: vincent, Male, 75yrs
Recorded Time: Jan 31, 2026 7:30:44 PM
Duration: 30s

Heart Rate: 136 bpm
Leads: 1
Result: Possible - ST Depression, Tachycardia

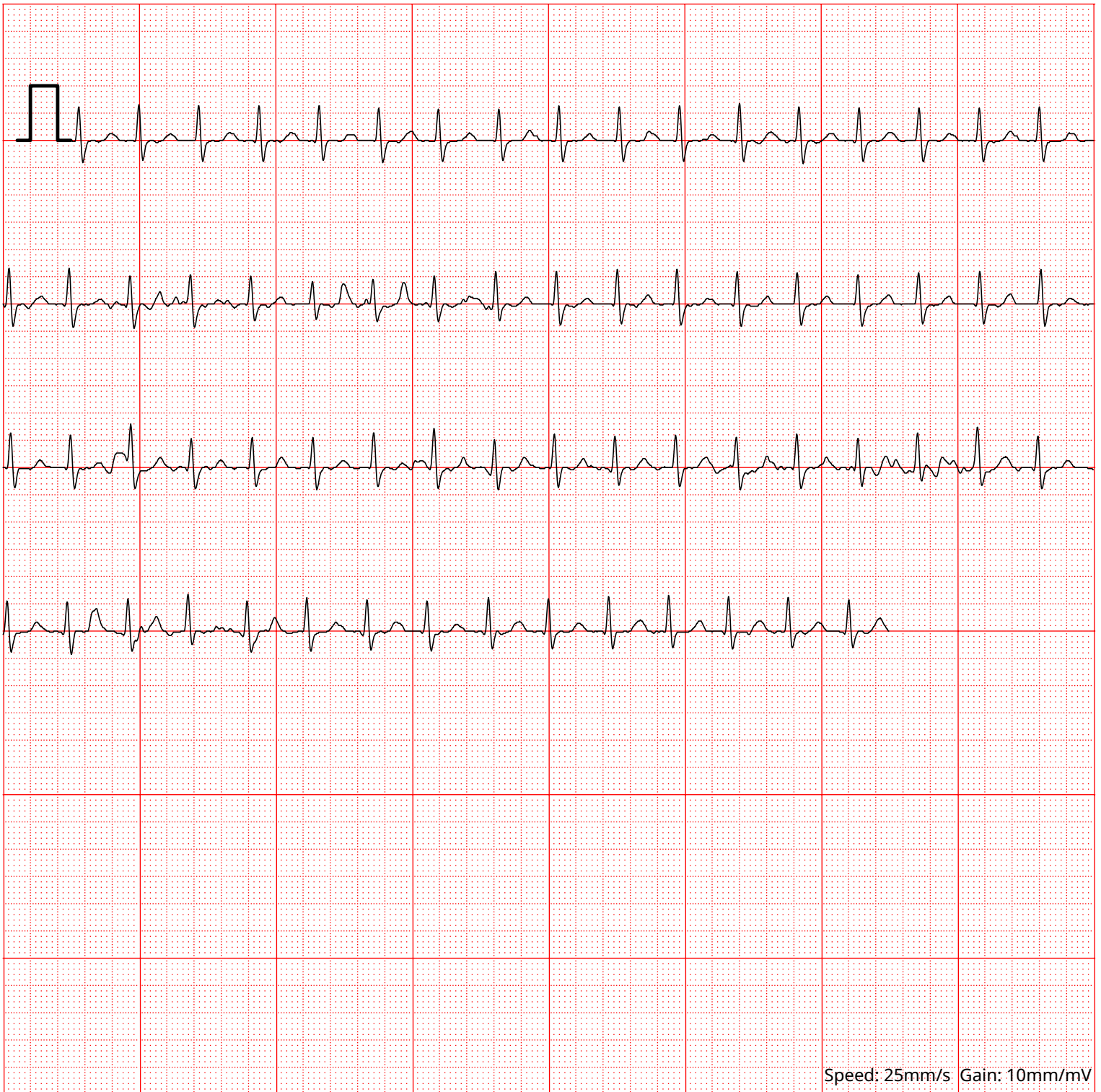

Remark: