

EMAY ECG Report

User: vincent, Male, 75yrs
Recorded Time: Jan 28, 2026 12:50:50 PM
Duration: 30s

Heart Rate: 123 bpm
Leads: 1
Result: Possible - Arrhythmia, Tachycardia

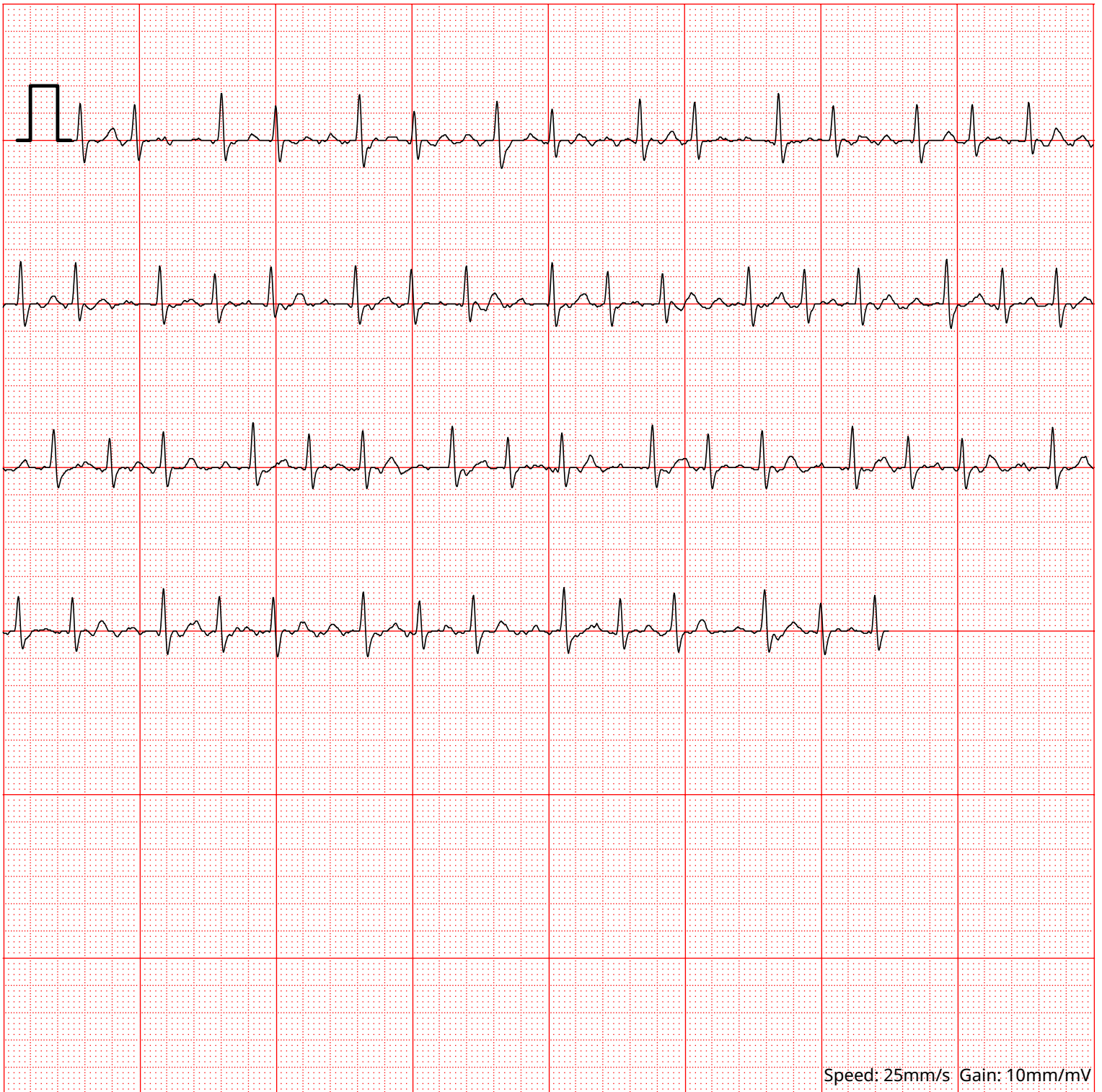

Remark: