

EMAY ECG Report

User: vincent, Male, 75yrs
Recorded Time: Jan 1, 2026 11:16:57 PM
Duration: 30s

Heart Rate:	132 bpm
Leads:	1
Result:	Possible - Tachycardia

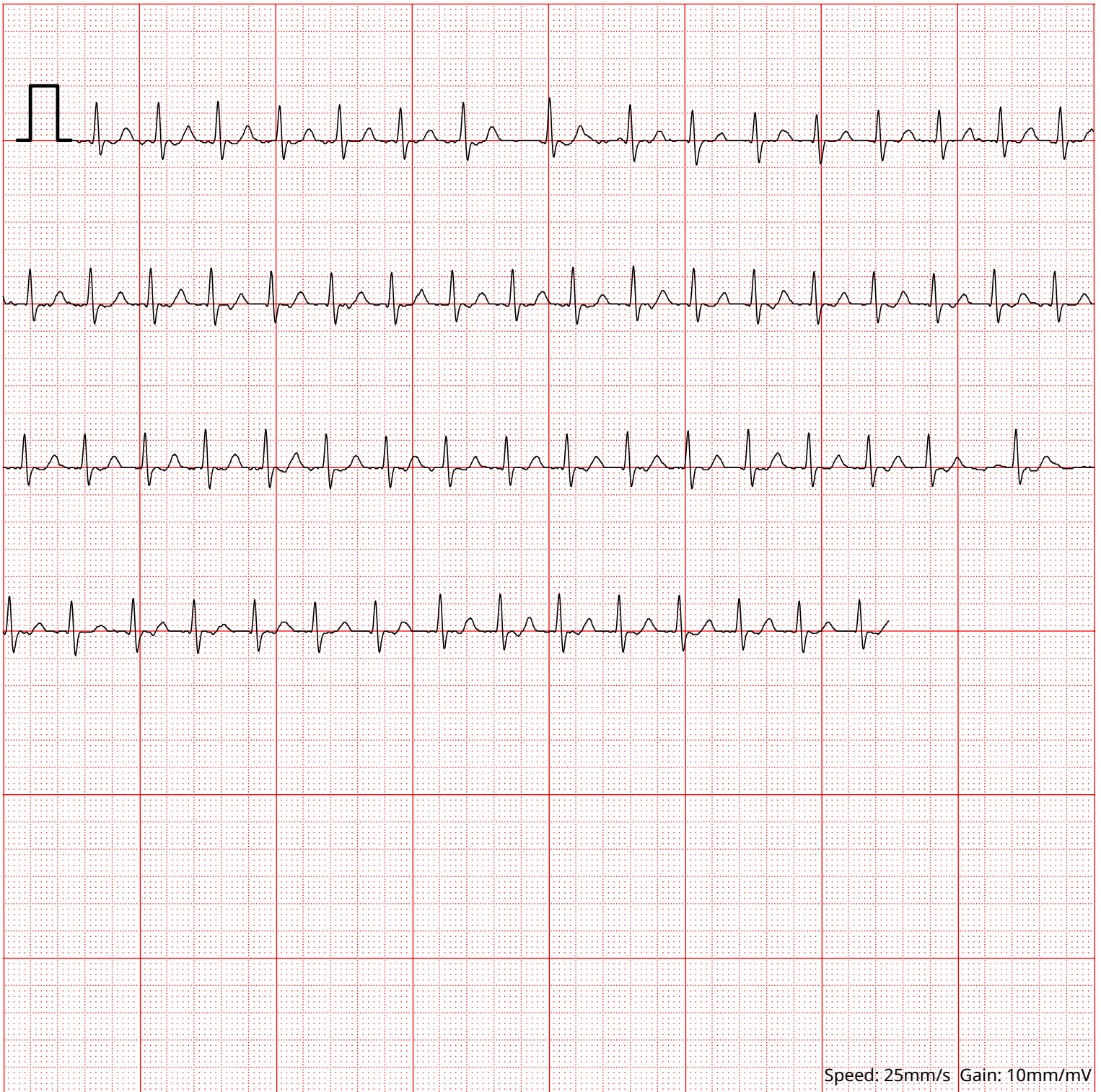

Remark: