

EMAY ECG Report

User: vincent, Male, 75yrs
Recorded Time: Jan 19, 2026 3:20:45 PM
Duration: 30s

Heart Rate: 155 bpm
Leads: 1
Result: Possible - ST Depression, Tachycardia

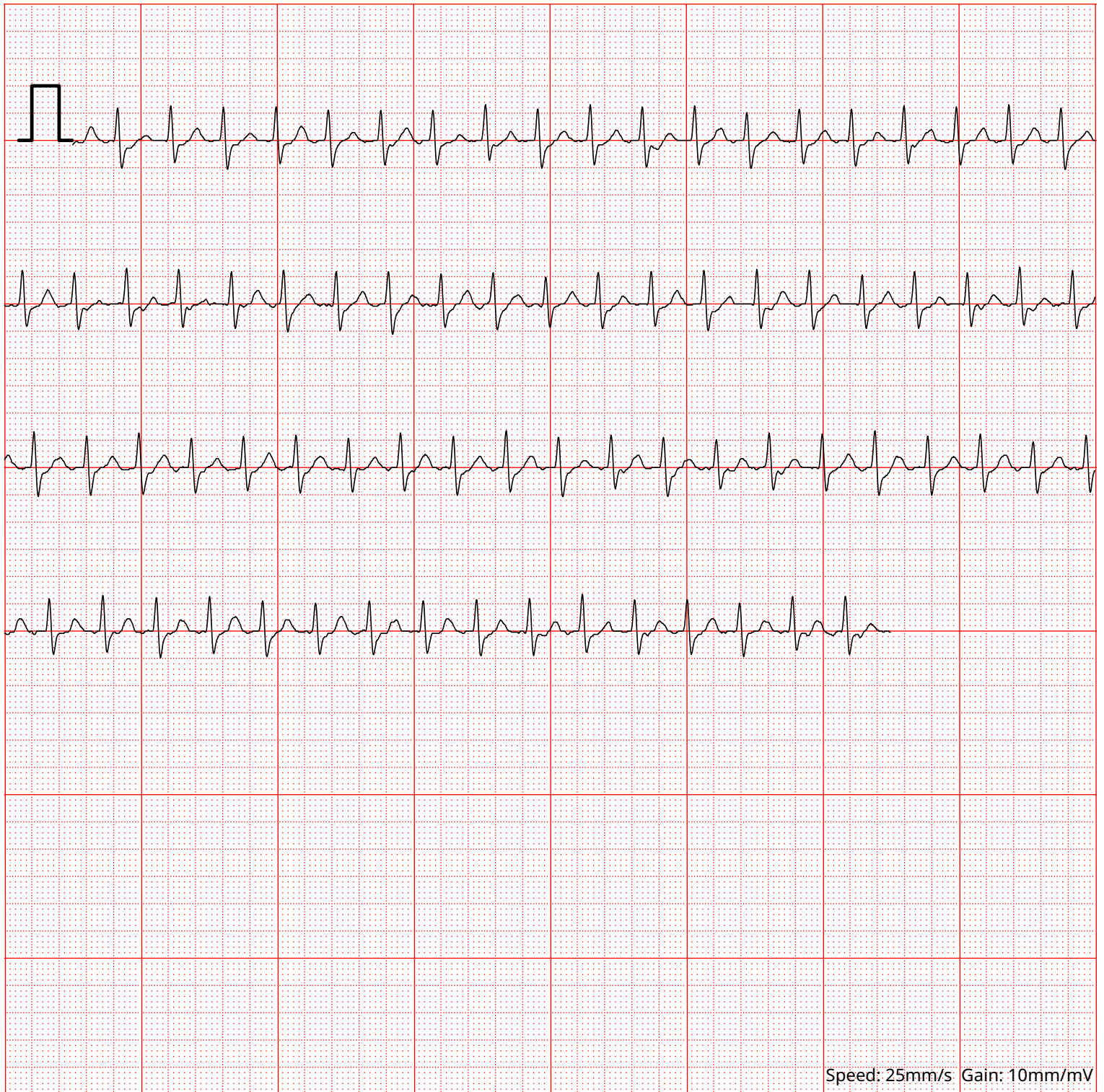

Remark: