

EMAY ECG Report

User: vincent, Male, 76yrs
Recorded Time: Feb 2, 2026 7:02:18 PM
Duration: 30s

Heart Rate: 107 bpm
Leads: 1
Result: Possible - Arrhythmia, Tachycardia



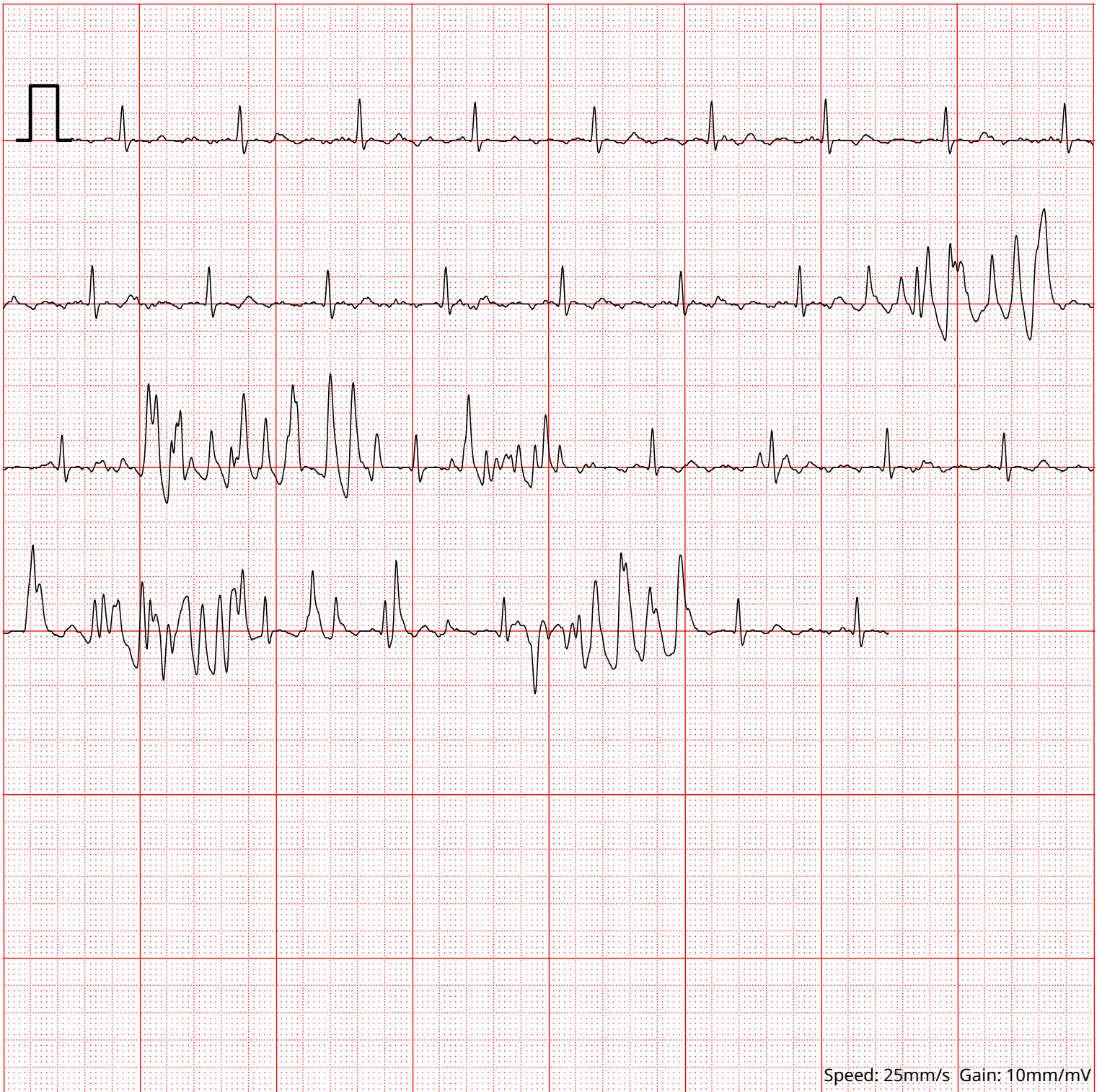

Speed: 25mm/s Gain: 10mm/mV

Remark: